EXHIBIT E

Adenoidectomy and Tonsillectomy Surgery

Adenoidectomy and Tonsillectomy Surgery



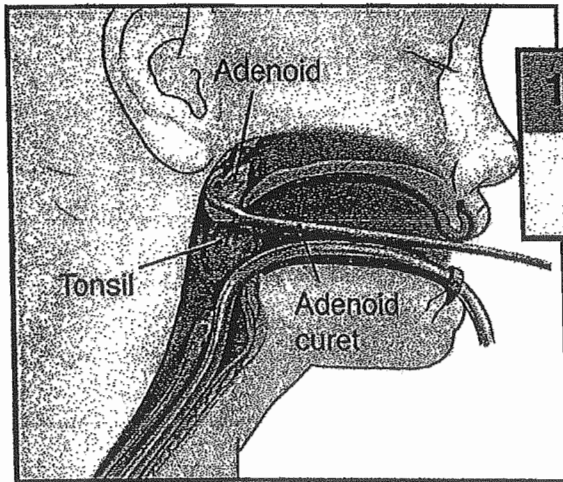

1 Midline adenoid tissue removed with an adenoid curet



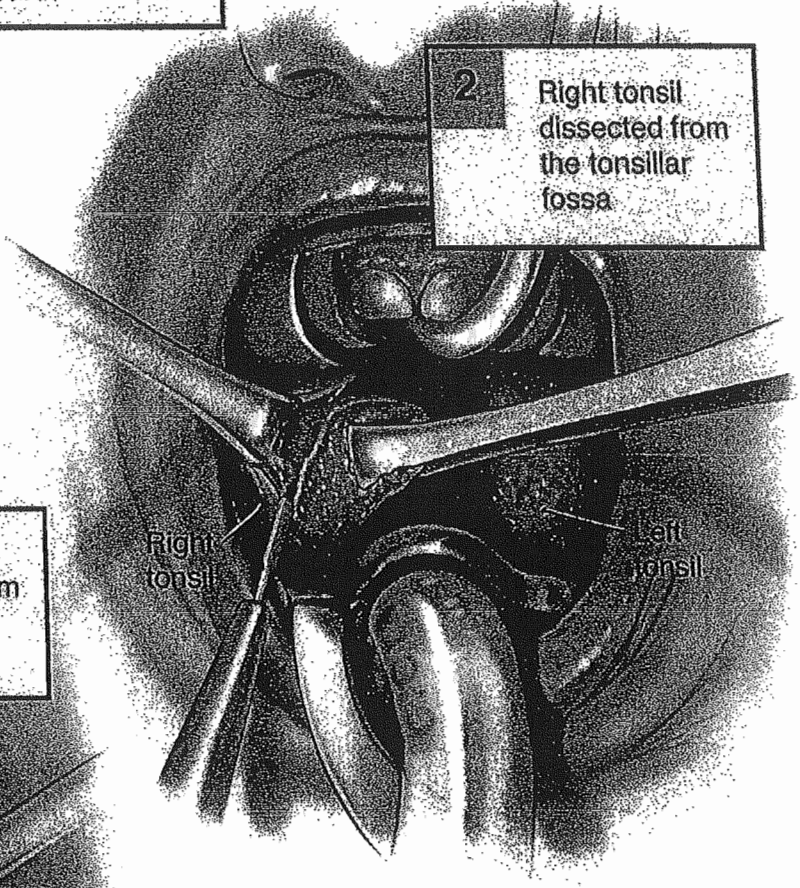

2 Right tonsil dissected from the tonsillar fossa



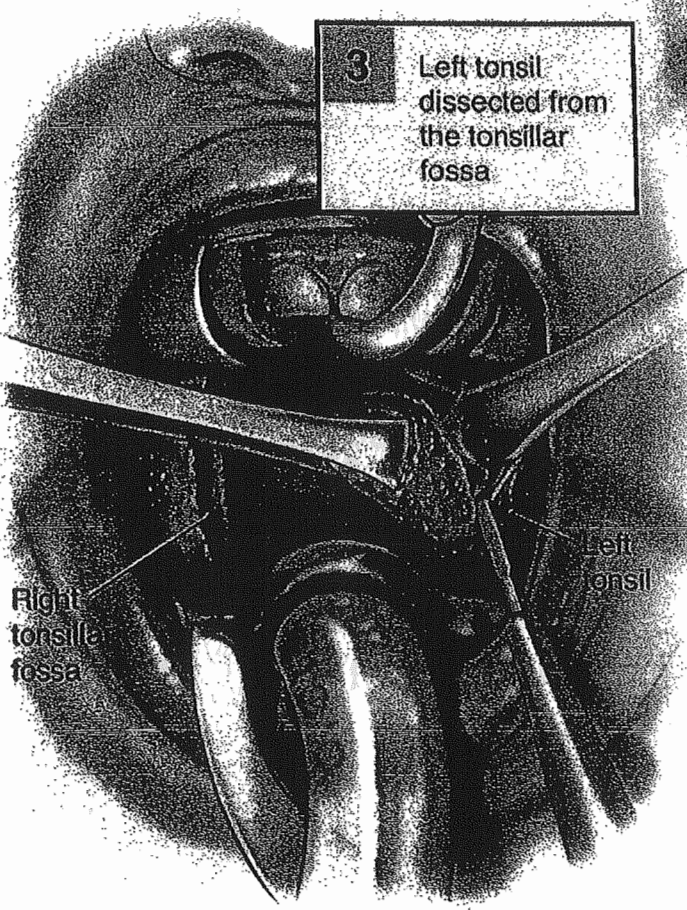

3 Left tonsil dissected from the tonsillar fossa



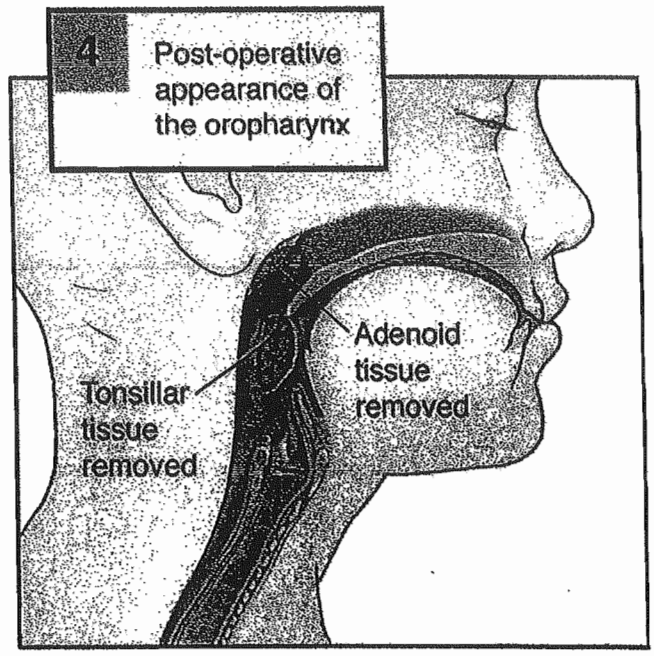

4 Post-operative appearance of the oropharynx

EXHIBIT
"E"
tabbles